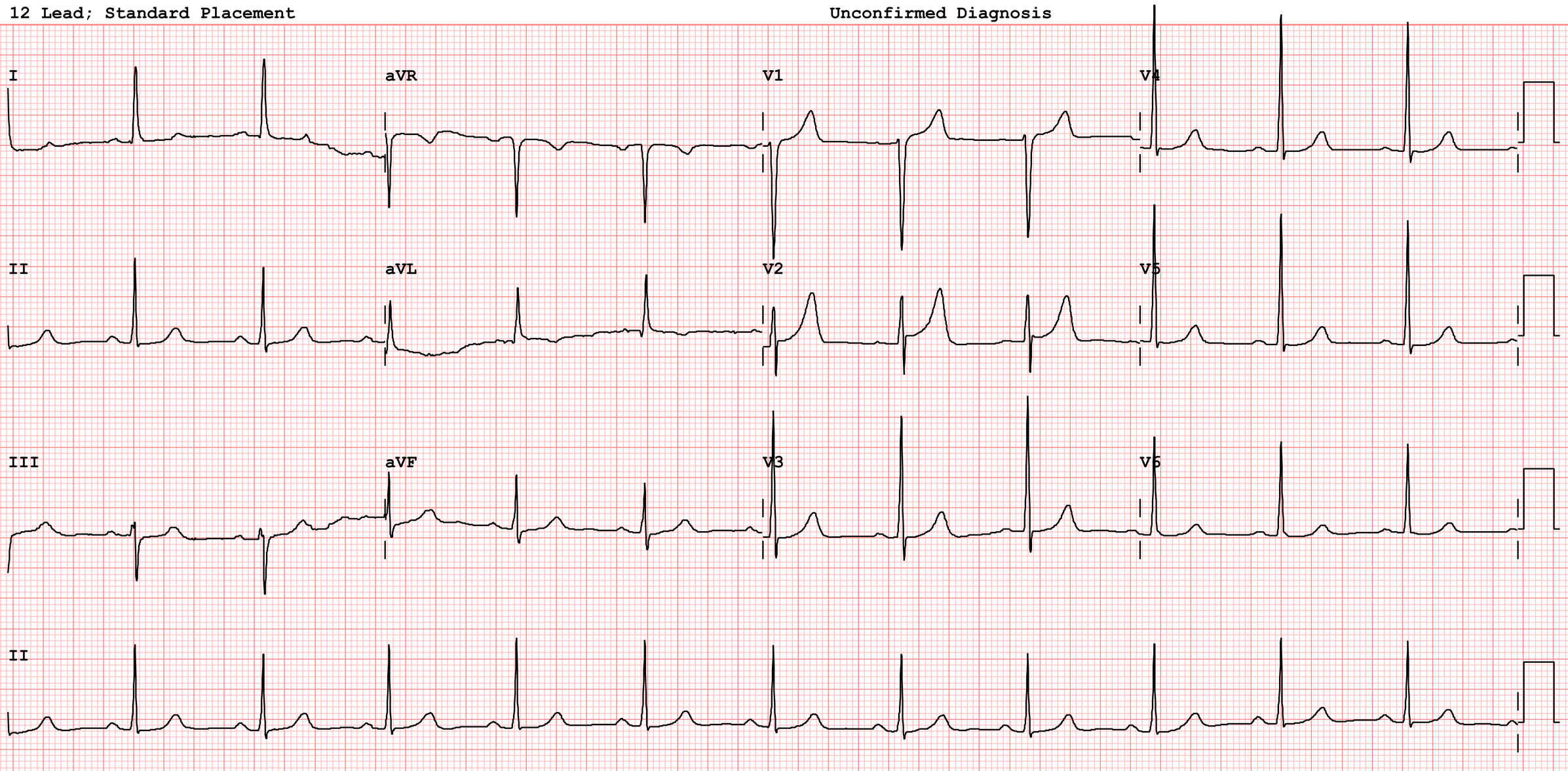
ANNAPUREDDY KASPAREDDY 29/11/2022 10:30:47

71 Years Male SRINIVASA HEART CENTRE,HNK,WGL.

Rate	71	. SINUS RHYTHM.....normal P axis, V-rate 50- 99
RR	845	. ABNORMAL R-WAVE PROGRESSION, EARLY TRANSITION.....QRS area>0 in V2
PR	163	. CONSIDER LEFT VENTRICULAR HYPERTROPHY.....(S V1/V2+R V5/V6) >3.50mV
QRSD	79	
QT	385	
QTcB	419	
QTcF	407	
--AXIS--		
P	36	
QRS	14	
T	78	

- ABNORMAL ECG -

12 Lead; Standard Placement Unconfirmed Diagnosis



Device: Speed: 25 mm/sec Limb: 10 mm/mV Chest: 10.0 mm/mV F 60~ 0.15-150 Hz 100B CL P?